

**CASE 5****ATYPICAL HAND, FOOT & MOUTH DISEASE (HFMD) – COXSACKIEVIRUS A6 (CVA6)**

---

**PATIENT:** Two-year-old female

**DETAILS:** Oral ulcers as well as rash and lesions on hands, feet, arms, and legs.

**OUTCOME:** Confirmed Coxsackievirus A6



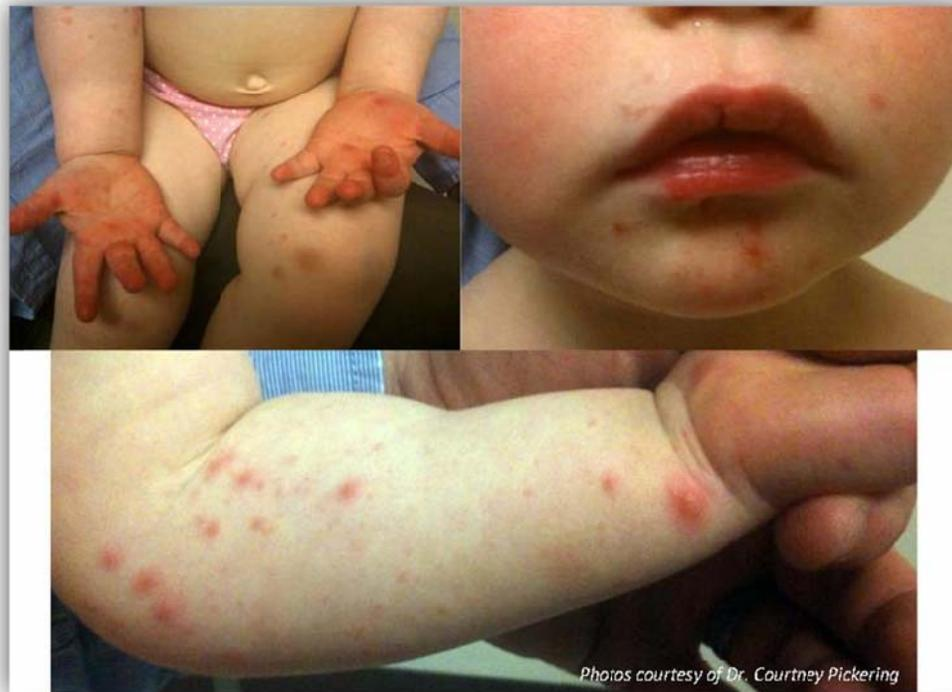

---

PHOTOS COURTESY OF DR. COURTNEY PICKERING  
DATABASE MAINTAINED BY MARIA SALAS, MPH & TU MY TO, MPH – CDPH

ADDED ON:  
8/16/12