

CASE 4**ATYPICAL HAND, FOOT & MOUTH DISEASE (HFMD) – COXSACKIEVIRUS A6 (CVA6)**

PATIENT: Eight-month-old male

DETAILS: Oral ulcers and rash on hands, feet, and elbows.

OUTCOME: Confirmed Coxsackievirus A6



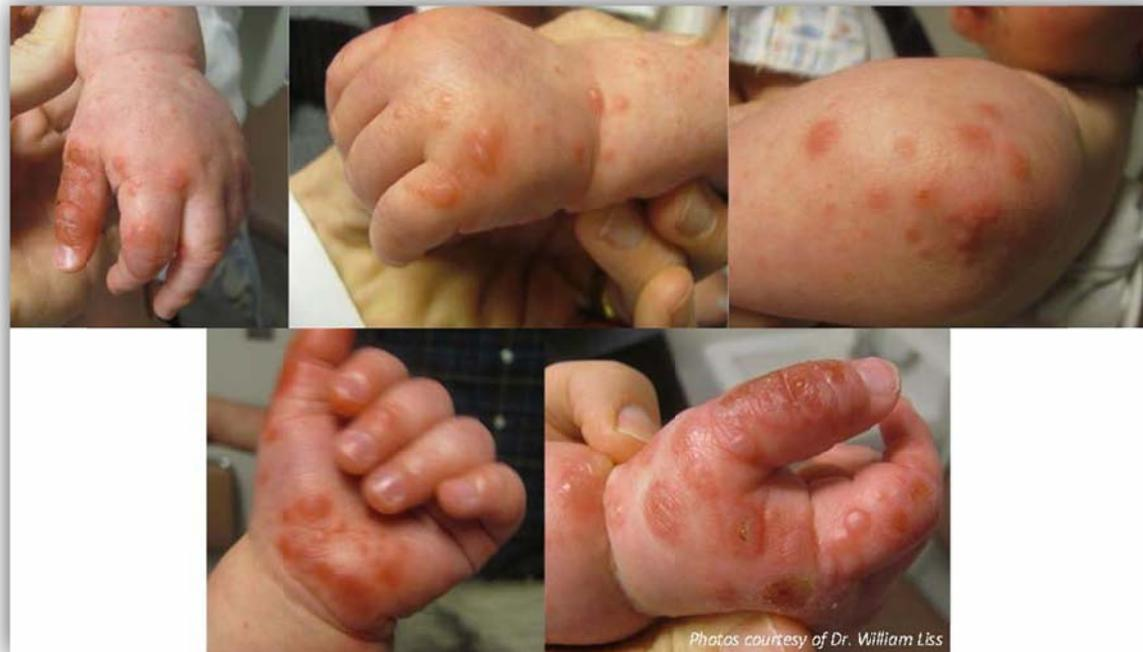

PHOTOS COURTESY OF DR. WILLIAM LISS
DATABASE MAINTAINED BY MARIA SALAS, MPH & TU MY TO, MPH – CDPH

ADDED ON:
8/16/12