

CASE 3**ATYPICAL HAND, FOOT & MOUTH DISEASE (HFMD) – COXSACKIEVIRUS A6 (CVA6)**

PATIENT: Ten-month-old female

DETAILS: Non-vesiculated lesions on hands, feet, and face. Also presented with high fever and pharyngeal erythema.

OUTCOME: Confirmed Coxsackievirus A6.



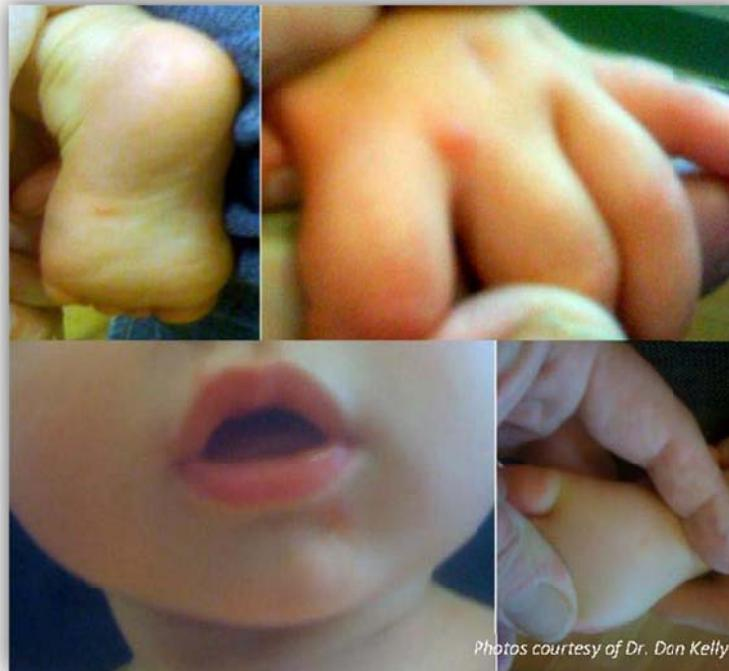

PHOTOS COURTESY OF DR. DAN KELLY
DATABASE MAINTAINED BY MARIA SALAS, MPH & TU MY TO, MPH – CDPH

ADDED ON:
8/16/12