



Dengue Petechiae and tourniquet test pictures
-Photo Courtesy of Centers for Disease Control & Prevention



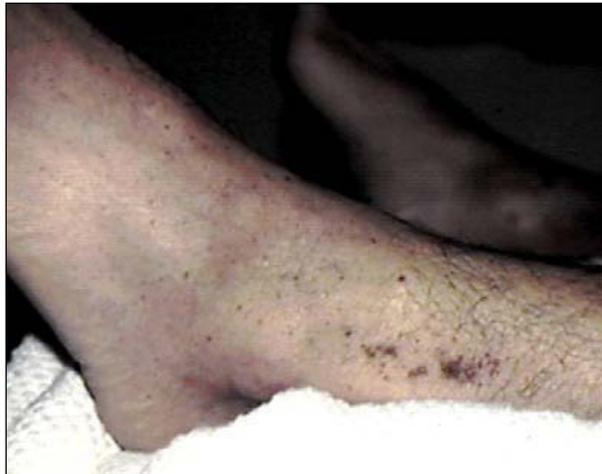

Dengue Fever
-Photo Courtesy of Centers for Disease Control & Prevention



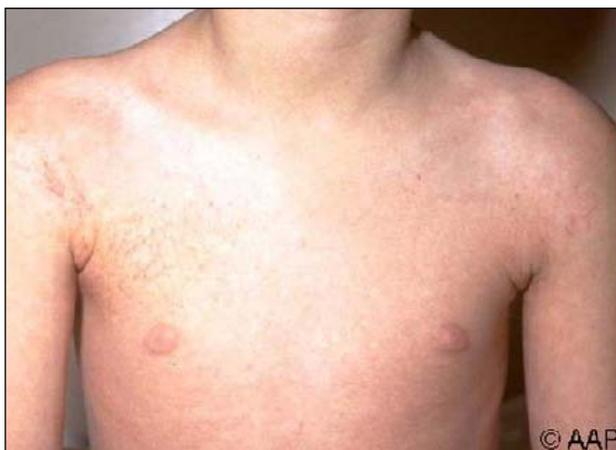

Rash from taking Amoxicillin During Infectious Mononucleosis–Epstein Barr Virus Infection



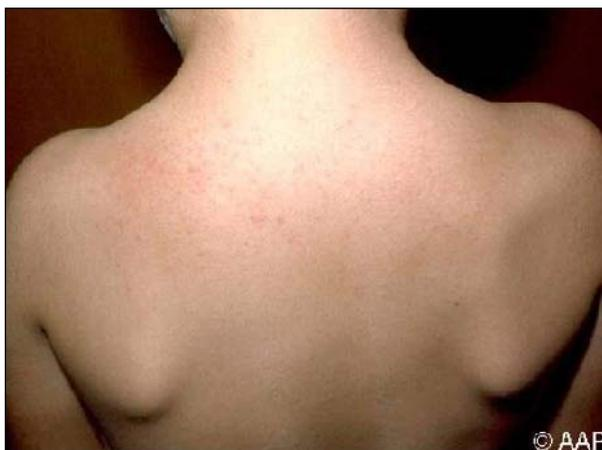

Enterovirus Rash



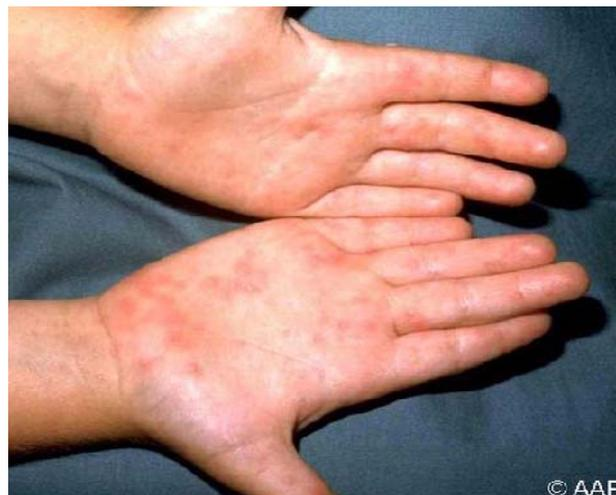

Enterovirus Rash: Hand, Foot & Mouth Disease



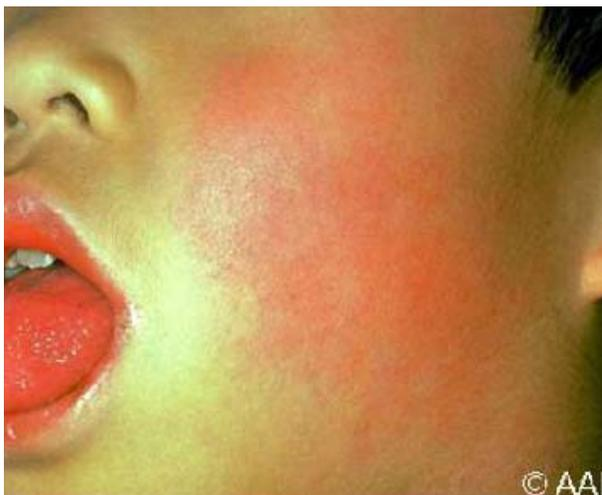

Mucocutaneous Lymph Node Syndrome (Kawasaki Disease)

All photos used with permission of American Academy of Pediatrics unless otherwise noted.



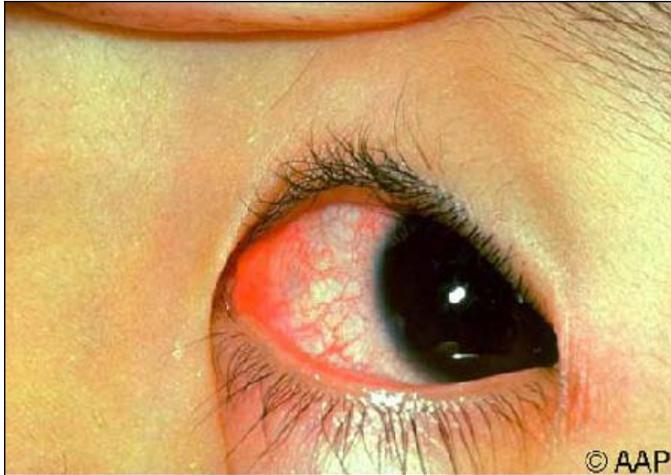

Mucocutaneous Lymph Node Syndrome (Kawasaki Disease)



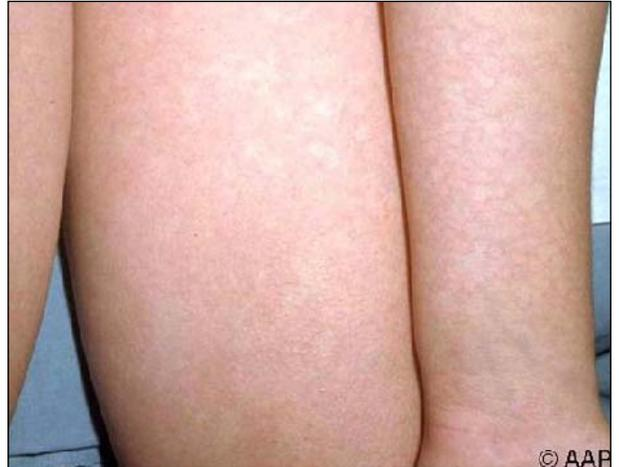

Parvovirus Rash



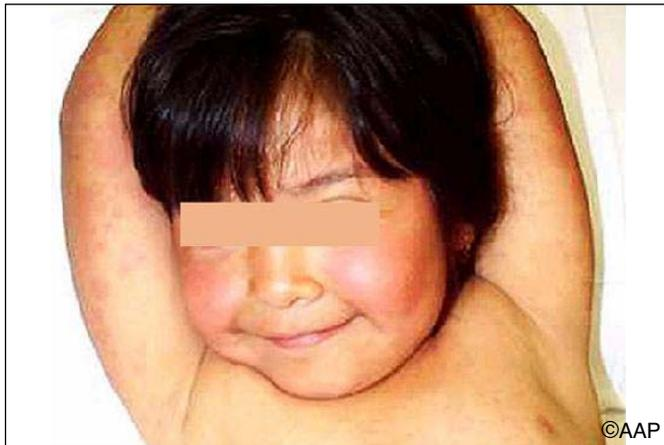

Parvovirus Rash



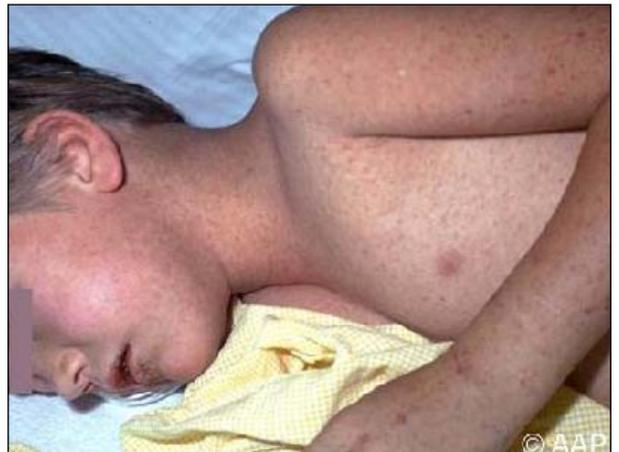

Rocky Mountain Spotted Fever



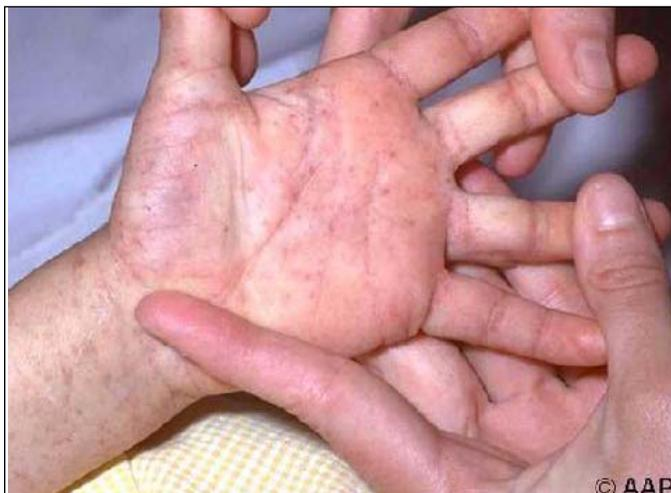

Rocky Mountain Spotted Fever



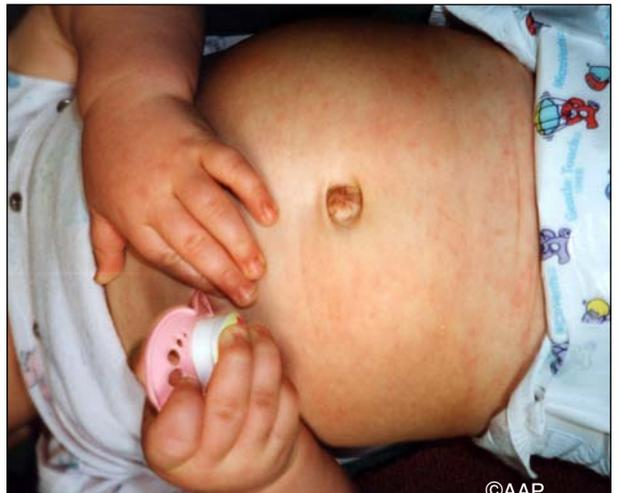

Roseola Rash

All photos used with permission of American Academy of Pediatrics unless otherwise noted.



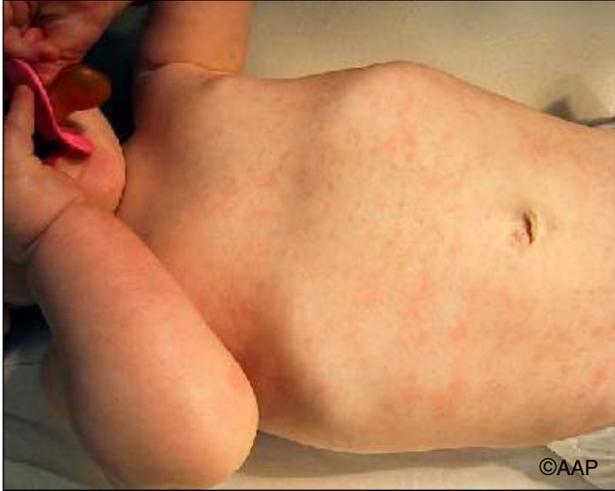

Roseola Rash



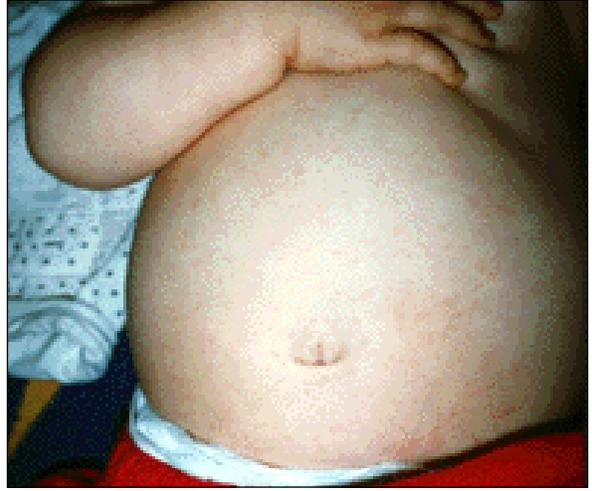

Roseola
-reprinted with the permission of Cambridge University Press



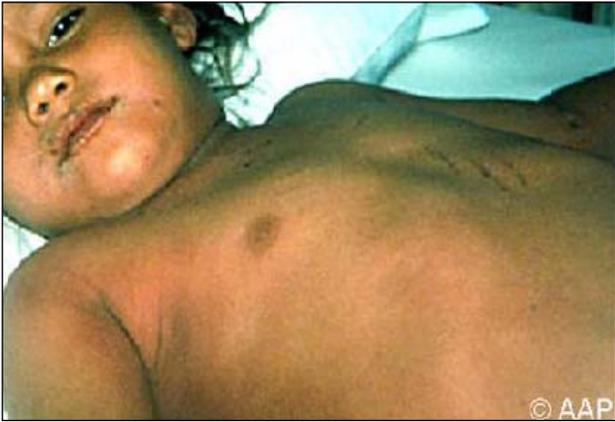

Scarlet Fever



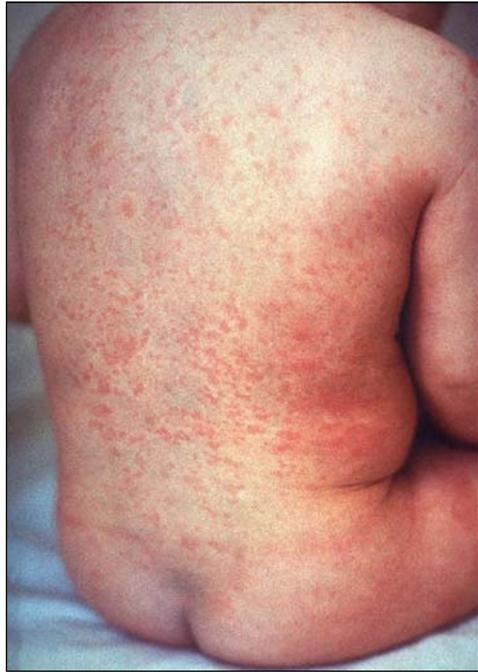

Rubella
-Photo Courtesy of Centers for Disease Control & Prevention



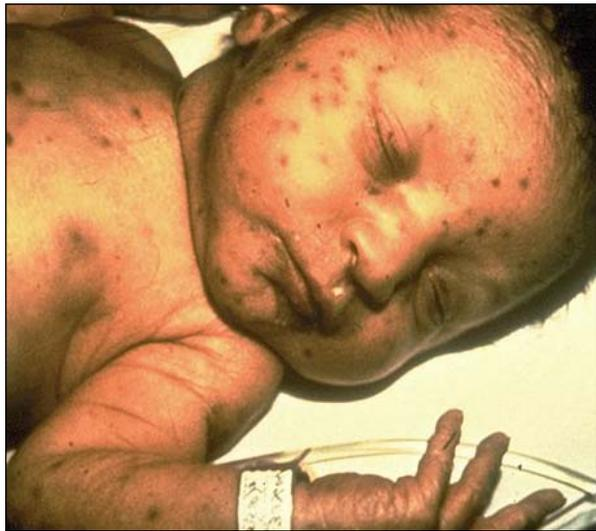

Blueberry Muffin Rash from Congenital Rubella Syndrome
-Photo Courtesy of Centers for Disease Control & Prevention

All photos used with permission of American Academy of Pediatrics unless otherwise noted.